DOI Number: 10.5958/j.2277-3371.3.2.003

# **Hysteroscopic Visualization of Bubaline** Uterus

G.N. Purohit\*, Swati Ruhil, Amit Kumar Chaudhary, Vikas Chaudhary, Mitesh Gaur, Kamlesh Jeengar and Mahesh Prajapat

Department of Veterinary Gynecology and Obstetrics, College of Veterinary and Animal Science, Rajasthan University of Veterinary and Animal Sciences, Bikaner, Rajasthan, 334001, India.

#### **Abstract**

Hysteroscopic visualization of buffalo uteri (n=20) was performed using a rigid endoscope. The genitals from estrus buffaloes (20.0%) revealed the presence of uterine wall folding and presence of mucus whereas; haemorrhages on the uterine wall could be visualized in 5% of the genitalia. It was concluded that hysteroscopic visualization of bubaline uterus can provide additional information on the internal uterine structures.

Keywords: Buffalo, hemorrhage, hysteroscopy, uterus.

## Introduction

Approaches to visualize internal reproductive structures in buffaloes include ultrasonography (Karen et al., 2007; Ferreira et al., 2012), color Doppler (Hussein, 2013) and other in vivo imaging technologies (Purohit, 2008). However, these techniques do not directly visualize the reproductive organs like the lumen of uterus. In many species like mares (Berezowski, 2002), bitches (Moxon et al., 2012), ewes (Bigolin et al., 2007) and camelids (Poma and Diaz,

1980) hysteroscopy has gained popularity for direct visualization of the internal morphology of uterus and other organs thus increasing knowledge on the slightest pathophysiological changes. The major obstacle to the wide scale clinical use of hysteroscopy in cattle and buffalo is the structure of the cervical os, lack of skilled personnel and the high initial cost. In the present communication we report the hysteroscopic visualization of bubaline uterus.

# **Material and Methods**

Bubaline genitalia (n=20) were collected from abattoir and placed in warm (37-39°C) Dulbecco's PBS containing 0.1% antibiotic-antimycotic for transportation to laboratory. In the laboratory, genitalia were rinsed with warm (32-37°C) 0.9% NaCl. Forward rigid oblique telescope 30°, diameter 5.5mm, length 54cm with fiber optic light transmission incorporated (Karl Storz) was used to visualize the bubaline genitalia. Genitalia were held from ventral side by inserting finger in the intercornual ligament pocket. The rigid endoscope

\*Corresponding Author: gnpobs@gmail.com

MS Received: 27th April, 2013 MS Accepted: 29th August, 2013 was passed into uterine lumen through cervix. The uterine lumens of all twenty genitalia were examined. The pictures were saved in the AIDA compact system attached to the rigid endoscope.

### **Results**

None of the genitalia examined were gravid. Corpora lutea were present on the ovaries attached to seven genitalia (35.0%) and indicated cyclicity in these buffaloes. Further hysteroscopic examination of the uteri revealed that there was no specific finding in the lumen and no mucus could be observed. The uterine folds were less prominent.

In four buffalo genitals (20.0%) mature ovulatory follicles were observed. Presumably these genitals were from animals in estrus. Endoscopic examination revealed distinct uterine folds and mucus (Fig. 1).

In 45.0% of the genitalia from buffaloes the ovaries evidenced the presence of small follicles, but no CL or mature follicles were evident. Endoscopic examination of these uteri revealed no specific findings but in I (5%) uterus hemorrhages over the musculature of the uterine wall were observed (Fig. 2 and Fig 3) without other specific change.

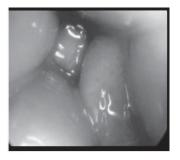

**Fig 1:** Hysteroscopic picture of a estrus buffalo uterus showing uterine wall folding and mucus

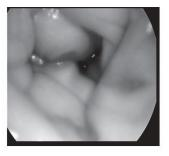

Fig 2: Hysteroscopic view of hemarranges on the uterine wall of a buffalo.

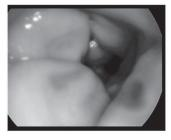

Fig 3: Hysteroscopic view of hemarrahges on the uterine wall of a buffalo (Different location).

## **Discussion**

Endoscopy provides a technique for direct visualization of lumen of internal organs. Hysteroscopy has advantages over ultrasonography as it can visualize minor uterine pathologies like hemorrhages, small growths, ulcers etc., not easily traceable by ultrasonography. The visualization of post partum uterine infections has been done using

hysteroscopy in cattle (Mardoc et al., 2007; Drillich et al., 2010; Madoz et al., 2010) but similar reports are unavailable for the buffalo. The endoscopic visualization of mucus and uterine folding during the present study is similar to that reported in cattle (Devine and Lindsay, 1984). However, the findings of haemorrhages during the present study are difficult to explain and need further studies. The rigid endoscope used in the present study is not commonly used in cows (Mardoc et al., 2007; Drillich et al., 2010; Madoz et al., 2010) and instead a flexible endoscope is used for hysteroscopic examination. Studies on buffaloes using a flexible hysteroscope are suggested. It was concluded that hysteroscopic visualization of bubaline uterus can provide additional information on the internal uterine structures.

# References

- Berezowski, C. 2002. Diagnosis of a uterine leiomyoma using hysteroscopy and a partial ovariohysterectomy in a mare. Can. Vet. J. 43: 968-970.
- Bigolin, S., Faqundes, D.J., Rivorie, H.C., Fagundes, A.T., Simoes, R., Simoes, Mde. J. 2007. Hysteroscopic sterilization with occlusion of sheep uterine tube using n-butyl-2cyanoacrylate adhesive. Acta. Cir. Bras. 22: 401-406.
- Devin, D.A., Lindsay, F.E. 1984. Hysteroscopy in the cow using a flexible fiberscope. Vet. Rec. 115: 627-628.
- Drillich, M., Madoz, V., Galler, E., Schlegl, R., De la Sota, R.L., Baumgartner, W., Wolfgang, H. and Franz, S. 2010. Use of hysteroscopy as a tool in research

- on bovine metritis and endometritis. Proc 26th Congress World Assoc Buiatrics, Chile.
- Ferreira, J.C.P., Martin, I. Irikura, C.R., Gimenes, L.U., Fujiraha, C.J., Jorge, A.M., Oba, E. 2012. Ultrasonographic monitoring of early pregnancy development in Murrah buffalo heifers. J. Anim. Plant Sci. 22: 377-383.
- Hussein, H.A. 2013. Validation of color Doppler ultrasonography for evaluating the uterine blood flow and perfusion during late normal pregnancy and uterine torsion in buffaloes. Theriogenology **79**: 1045-1053.
- Karen A, Darwish S, Ramoun A, Tawfeek K, Van Hanh N, de Sousa N M, Sulon J, Szenci O, Beckers J F. 2007. Accuracy of ultrasonography and pregnancy associated glycoprotein test for pregnancy diagnosis in buffaloes. Theriogenology 68: 1150-1155.
- Madoz, L.V., De la Sota, R.L., Suzuki, K., Heuwieser, W., Drillich, M. 2010. Use of hysteroscopy for the diagnosis of postpartum clinical endometritis in dairy cows. Vet. Rec. 167: 142-144.
- Mardoc, R., Kubiak, K., Jankowski, M., Nicpon, J. 2007. Hysteroscopy in cows-Picture of postparturient metritis. Electronic J. Polish Agric. Univ. 4:1-
- Moxon, R., Batty, H., Irons, G., England, G.C.W. 2012. Periovulatory changes in the endoscopic appearance of reproductive tract and teasing behavior in bitch. Theriogenology 78: 1907-1916.
- Poma, P.A., Diaz, A. 1980. Hysteroscopy in the diagnosis of endometrial carcinoma. J. Am. Geriatr. Soc. 28:130-132.
- Purohit, G.N. 2008. Recent developments in the diagnosis and therapy of repeat breeding cows and buffaloes. CAB Reviews: Perspectives in Agric. Vet. Sci. Nutr. Natural Resources, 3: 1-34.